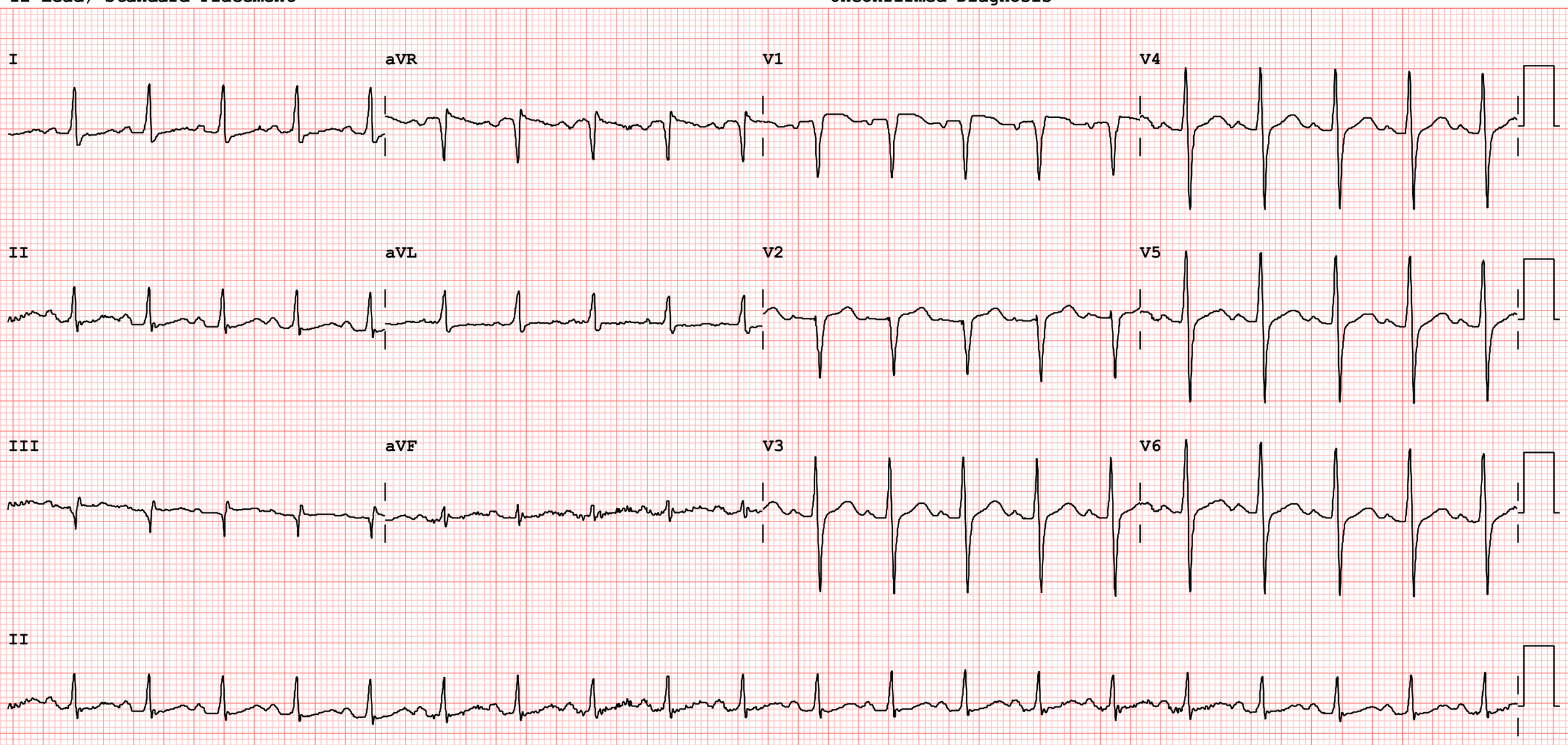
GURRALA YAKAIAH 29/01/2024 19:45:25

42 Years Male SRINIVASA HEART CENTRE,HNK,WGL.

Rate	122	. SINUS TACHYCARDIA.....rate> 99
RR	492	. PROBABLE ANTEROSEPTAL INFARCT, OLD.....Q >30mS & abn ST-T, V1-V2
PR	159	
QRSD	95	
QT	330	
QTcB	470	
QTcF	418	
--AXIS--		
P	65	
QRS	20	
T	57	

- ABNORMAL ECG -

12 Lead; Standard Placement Unconfirmed Diagnosis



Device: Speed: 25 mm/sec Limb: 10 mm/mV Chest: 10.0 mm/mV F 60~ 0.15-150 Hz 100B CL P?